

Genomic profiling and directed ex vivo drug analysis of an unclassifiable myelodysplastic/myeloproliferative neoplasm progressing into acute myeloid leukemia

Hyrenius-Wittsten, Axel; Sturesson, Helena; Bidgoli, Mahtab; Jonson, Tord; Ehinger, Mats; Lilljebjörn, Henrik; Scheding, Stefan; Andersson, Anna K.

Genes Chromosomes and Cancer

DOI:

10.1002/gcc.22384

2016

Document Version: Peer reviewed version (aka post-print)

Link to publication

Citation for published version (APA):

Hyrenius-Wittsten, A., Sturesson, H., Bidgoli, M., Jonson, T., Ehinger, M., Lilljebjörn, H., Scheding, S., & Andersson, A. K. (2016). Genomic profiling and directed ex vivo drug analysis of an unclassifiable myelodysplastic/myeloproliferative neoplasm progressing into acute myeloid leukemia. Genes Chromosomes and Cancer, 55(11), 847-854. https://doi.org/10.1002/gcc.22384

Total number of authors:

General rights

Unless other specific re-use rights are stated the following general rights apply: Copyright and moral rights for the publications made accessible in the public portal are retained by the authors and/or other copyright owners and it is a condition of accessing publications that users recognise and abide by the legal requirements associated with these rights

- Users may download and print one copy of any publication from the public portal for the purpose of private study
- You may not further distribute the material or use it for any profit-making activity or commercial gain
 You may freely distribute the URL identifying the publication in the public portal

Read more about Creative commons licenses: https://creativecommons.org/licenses/

If you believe that this document breaches copyright please contact us providing details, and we will remove access to the work immediately and investigate your claim.

LUND UNIVERSITY

PO Box 117 221 00 Lund +46 46-222 00 00

Download date: 04. Jul. 2025

Genomic Profiling and Directed Ex Vivo Drug Analysis of an Unclassifiable

Myelodysplastic/Myeloproliferative Neoplasm Progressing into Acute Myeloid

Leukemia

Axel Hyrenius-Wittsten¹, Helena Sturesson¹, Mahtab Bidgoli², Tord Jonson², Mats Ehinger³,

Henrik Lilljebjörn¹, Stefan Scheding^{4,5} and Anna K Andersson^{1*}

¹Lund University, Faculty of Medicine, Department of Laboratory Medicine Lund, Division

of Clinical Genetics, Lund, Sweden

²Lund University, Skane University Hospital, Department of Clinical Genetics, Lund, Sweden

³Lund University, Skane University Hospital, Department of Pathology, Lund, Sweden

⁴Lund University, Faculty of Medicine, Department of Laboratory Medicine Lund, Lund

Stem Cell Center, Lund, Sweden

⁵Lund University, Skane University Hospital, Department of Hematology, Lund, Sweden

RUNNING HEAD: Genetic profiling of MDS/MPN-U

*Correspondence to: Anna Andersson, Division of Clinical Genetics, Lund University, BMC

C13, 221 84, Lund, Sweden. E-mail: Anna.Andersson@med.lu.se, Phone: +46 46-2228268,

Fax +46 46-131061

Supported by: The Swedish Childhood Cancer Foundation, The Swedish Cancer Foundation,

The Swedish Research Council, BioCARE, The Gunnar Nilsson Foundation Cancer Society,

Ellen Bachrachs Memorial Foundation, ALF grant (Government Public Health).

Myelodysplastic/myeloproliferative neoplasms, unclassifiable (MDS/MPN-U) are rare genetically heterogeneous hematologic diseases associated with older age and a poor prognosis. If the disease progresses into acute myeloid leukemia (AML), it is often refractory to treatment. To gain insight into genetic alterations associated with disease progression, we used whole exome sequencing and single nucleotide polymorphism arrays to characterize the bone marrow and blood samples from a 39-year-old woman at MDS/MPN-U diagnosis and at AML progression, in which routine genetic diagnostics had not identified any genetic alterations. Our data revealed the presence of a partial tandem duplication of the *MLL* gene as the only detectable copy number change and 11 non-silent somatic mutations, including *DNMT3A* R882H and *NRAS* G13D. All somatic lesions were present both at initial MDS/MPN-U diagnosis and at AML presentation at similar mutant allele frequencies. The patient has since had two extramedullary relapses and is at high risk of a future bone marrow relapse. A directed ex vivo drug sensitivity analysis showed that the patient's AML cells are sensitive to, e.g., the MEK inhibitor trametinib and the proteasome inhibitor bortezomib, indicating that she may benefit from treatment with these drugs.

INTRODUCTION

Myelodysplastic/myeloproliferative neoplasms, unclassifiable (MDS/MPN-U) are rare heterogeneous diseases associated with older age (≥60 years), an inferior overall survival of 12.4-21.8 months, and progression to acute myeloid leukemia (AML) in 23-54% of the cases (Cannella et al., 2008; DiNardo et al., 2014; Wang et al., 2014). MDS/MPN-U belongs to the MDS/MPN World Health Organization category, a group of myeloid neoplasms that have both myelodysplastic and myeloproliferative features at diagnosis. This category also comprises atypical chronic myeloid leukemia, chronic myelomonocytic leukemia, juvenile myelomonocytic leukemia, and refractory anemia with ring sideroblasts and thrombocytosis (Vardiman et al., 2009). Of these, MDS/MPN-U is the least well characterized group and no specific genetic alterations have been found; instead they share many alterations with myeloid disorders, including isolated trisomy 8 and recurrent mutations in, e.g., *DNMT3A*, *JAK2*, *KRAS/NRAS*, *RUNXI*, and *SETBP1* (Ernst et al., 2010; Meggendorfer et al., 2013; DiNardo et al., 2014; Wang et al., 2014). Recently, mutations in *ASXL1*, *TET2*, and *U2AF1* were shown to occur at high frequencies in MDS/MPN-U, with mutations in *U2AF1* being enriched in this subtype (Meggendorfer et al., 2014).

Few studies are available where genetic alterations occurring during the progression of MDS/MPN-U into AML have been studied (Hahm et al., 2015). Herein, we describe a unique case of an MDS/MPN-U, in a 39-year-old woman, that after two months of diagnosis progressed into AML. Using whole exome sequencing and high-resolution single nucleotide polymorphism (SNP) arrays, we identified a partial tandem duplication of the *MLL* gene (also called *KMT2A*) as the only copy number alteration and the presence of 11 validated somatic non-silent mutations, including *DNMT3A* R882H and *NRAS* G13D, all of which were present both at initial MDS/MPN-U diagnosis as well as at AML presentation. Importantly,

we further show that the leukemic cells upon progression into AML were responsive ex vivo to, e.g., the MEK inhibitor tramatenib and the proteasome inhibitor bortezomib.

MATERIALS AND METHODS

Patient History

A 39-year-old woman presented with an atypical bone marrow disease with pronounced leukocytosis, neutrophilia, monocytosis, considerable cervical lymphadenopathy, and enlarged submandibular glands. A lymph node biopsy revealed a disrupted architecture with confluent abnormal sheets of highly proliferating left-shifted myeloid cells including dysplastic granulocytes and monocytoid cells (Supplementary Figs. S1A and B and S2) and a low frequency of myeloid blasts, promonocytes, and monocytes (2%, 1%, and 4%, respectively, Supplementary Fig. S3A). The tumor masses were evaluated by a pathologist and determined to be an MDS/MPN-U. Analyses of the bone marrow recapitulated the morphological and immunophenotypic findings of the lymph node, but with a lower frequency of abnormal myeloid blast cells (0.1%; Supplementary Figs. S1C and S3B). Clinical genetic diagnostics revealed a normal female karyotype and lack of *BCR-ABL1*, *FIP1L1-PDGFRA*, and *JAK2* mutations.

The MDS/MPN-U progressed to AML two months after initial diagnosis, with elevated numbers of abnormal promonocytes and monocytes (19% and 23%, respectively; Supplementary Fig. S3C). Except for the loss of CD56 on the promonocyte-like cells in the AML specimen (data not shown), the phenotype of the AML cells was similar to that of the MDS/MPN-U cells (Supplementary Figs. S1D and S3A-C). An allogeneic bone marrow transplantation was performed in first complete remission, but the patient has since had two

extramedullary relapses with infiltrating immature myeloid cells (Supplementary Fig. S4 and Supporting Information for full patient history).

Patient Material

Bone marrow (BM) was collected at the time of presentation, and three months later when the patient had developed AML, a peripheral blood (PB) sample was collected. As constitutional DNA (germline control) for the genomic analyses, a skin biopsy was taken at first complete remission.

DNA Extraction

Mononucleated cells (MNCs) were purified from PB and BM with lymphoprep (AXIS-SHIELD, Oslo, Norway), and DNA and RNA were extracted. DNA from BM, PB, and cultured cells from the skin sample was extracted with the DNeasy Blood and Tissue kit (Qiagen, Hilden, Germany). Total RNA was extracted from BM and PB with the Trizol Reagent (Life Technologies Corp., Carlsbad, CA). The DNA quantity was assessed with the Qubit Fluorometer (Life Technologies, Paisley, UK). The RNA quantity and quality was assessed by the NanoDrop 1000 Spectrophotometer (Thermo Fisher Scientific Inc., Waltham, MA) and the Agilent 2100 Bioanalyzer (Agilent Technologies Inc., Santa Clara, CA) respectively.

Histopathology and Immunohistochemistry

Embedment, sectioning, hematoxylin–eosin staining, and immunohistochemistry of biopsies were performed according to standard clinical protocols. The Ki67 antibody (Dakos, Stockholm, Sweden) was used to estimate proliferation.

Immunophenotypic Analysis by Flow Cytometry

Sample preparation and staining were performed according to standard clinical protocols. Antibodies were purchased from BD (Becton, Dickinson and Company, Franklin Lakes, NJ). Samples were analyzed on a BC Navios (Beckman Coulter, Miami, FL).

High Resolution Genomic Profiling Using SNP Array

The SNP array analysis was performed using the 2.7M. CytoScan HD Array (Affymetrix, Santa Clara, CA) and the CytoScan assay protocol (Affymetrix). Briefly, 250 ng of DNA was fragmented into 150-2000 bp, ligated with adaptors, and PCR-amplified using the Titanium DNA Amplification Kit (Clontech Laboratories Inc., Mountain View, CA), followed by a second fragmentation into 25-125 bp; the DNA was then labeled and hybridized onto the 2.7M. CytoScan HD Array overnight using the Hybridization Oven 645 (Affymetrix). The arrays were next washed and stained in the Fluidics Station 450 (Affymetrix) and scanned in the GeneChip Scanner 3000 7G (Affymetrix). The SNP data were analyzed with the Chromosome Analysis Suite (ChAS; Affymetrix) and annotated based on Hg19. The number of markers required for calling an amplification or deletion was set to 25 and all called variants were then manually inspected.

Exome Capture and Sequencing

Exome capture and sequencing of the MDS/MPN-U, AML, and germline samples were performed by Ambry Genetics (Aliso Viejo, CA). In brief, whole exome target enrichment was performed using the VCRome kit (Roche NimbleGen, Madison, WI). Library preparation was prepared using kits and reagents from Illumina (Illumina, San Diego, CA), and 100 bp paired end sequencing was performed using the Illumina HiSeq platform.

Validation of the MLL-PTD

The MLL-PTD was validated by RT-PCR using the primer combinations 5.3+3.1c/654c and 5.3+4.1R as described (Caligiuri et al., 1996). Briefly, 2.5 µg RNA was converted into cDNA using standard protocols. The RT-PCR reaction was performed using the Platinum Taq DNA Polymerase kit (Life Technologies) according to the manufacturer's instructions using the following primers: 5.3 (5'-GGAAGTCAAGCAAGCAGGTC-3'), 3.1c/654c(5'-AGGAGAGAGTTTACCTGCTC-3'), 4.1R (5'-GCCTTGTTTCTAGTGACAGG-3') for 35 cycles (95°C, 1 min; 53°C, 1 min; 72°C, 1 min) (Caligiuri et al., 1996). Products were analyzed by agarose gel electrophoresis, purified using the QIAquick Gel Extraction Kit (Qiagen), followed by Sanger sequencing using the BigDye Terminator v1.1 Cycle Sequencing Kit (Life Technologies). Sequencing products were analyzed on the ABI 3130 Genetic Analyzer (Life Technologies; Applied Biosystems). Sequencing primers used: 5.3, 3.1c/654cand 4.1R (see above), (5'-GTCCAGAGCAGAGCAAACAG-3'), 3.2c/400c (5'-ACACAGATGGATCTGAGAGG-3'), and 4.2R (5'-GGAGCAAGAGGTTCAGCATC-3') (Caligiuri et al., 1996).

Validation of Somatic Mutations

For validation, putative non-silent mutations had to fulfill either of the following criteria; the putative mutation was present in both the MDS/MPN-U and the AML sample regardless of mutant allele frequency, or the gene was listed in the Cancer Gene Consensus from COSMIC (https://cancer.sanger.ac.uk/files/cosmic/current_release/cancer_gene_census.csv) with a mutant allele frequency of \geq 5%, or the putative mutation had a mutant allele frequency \geq 20% in either of the samples. This resulted in 58 putative non-silent mutations fulfilling at least one of the above criteria. Validation was performed on the MDS/MPN-U, AML, and germline

samples by PCR amplification of all 58 putative mutations, followed by adaptor ligation and deep sequencing using the Nextera XT DNA Sample Preparation Kit and NextSeq 500 System (Illumina). Primers were designed using Primer 3 (http://frodo.wi.mit.edu/primer3/); sequences are available upon request. In brief, 10 ng of DNA was amplified by PCR using the Platinum Taq DNA Polymerase kit (Life Technologies), 10 mM dNTP (GE Healthcare, Pollards Wood, UK), and primers (final conc. of 0.5 µM) for 30 cycles (94-95°C 0.5-1 min, 57-66°C 0.5-1 min, 72°C 0.5-2 min). Fragment sizes and approximate concentration, as compared with Lambda Hind III (Life Technologies), of PCR products were determined by agarose gel electrophoresis. The PCR products were purified using AMPure XP beads (Beckman Coulter Inc., Brea, CA) and prepared for sequencing using the Nextera XT DNA Sample Preparation Kit and Index Kit (Illumina). Briefly, the input amplicons were fragmented to approximately 300 bp and adapter sequences were added simultaneously using the Nextera XT transposome. Amplicons were then indexed and amplified using PCR and subsequently purified using Ampure XP beads. Sample libraries were pooled and sequencing was prepared according to the MiSeq protocol as described by the manufacturer. In addition, a selected set of 16 putative variants with a mutant allele frequency of $\geq 20\%$ from above was subjected to Sanger sequencing (GATC Biotech AG, Konstanz, Germany).

Sequencing Data Analysis

Paired end reads were aligned to UCSC build Hg19 using the BWA (version 0.6.2) aligner (Li and Durbin, 2009), and Picard (version 1.80) (http://picard.sourceforge.net) was used to merge files and deduplicate lanes. GATK (version 2.2.8) was used for quality recalibration and local realignment around insertion deletions (indels) (McKenna et al., 2010; DePristo et al., 2011). Putative sequence variants, single nucleotide variants (SNV), and indels were identified using Strelka (Saunders et al., 2012) and annotated using Annovar

(Wang et al., 2010). Presence of reads in the germline sample that cover the mutant allele is considered a germline variant. The position of a putative mutation is based on Hg19 and the effect at the protein level of a putative mutation was investigated using SIFT or Polyphen (Ng and Henikoff, 2003; Adzhubei et al., 2010).

Cell Culture

Viably frozen PB MNCs collected at AML diagnosis were thawed in IMDM (Sigma-Aldrich, Stockholm, Sweden) containing fetal bovine serum (FBS, Thermo Scientific, South Logan, UT) and DNase I (Sigma-Aldrich) and cells were finally resuspended in AML optimized cell culture medium consisting of IMDM supplemented with 15 % BIT 9500 Serum Substitute (StemCell Technologies, Cambridge, United Kingdom), 100 ng/ml SCF, 50 ng/ml FLT3-L, 20 ng/ml IL3, 20 ng/ml Granulocyte Colony-Stimulating Factor (G-CSF, all cytokines were purchased from Prepotech, Rocky Hill, NJ), 100 μM β-mercaptoethanol (Sigma-Aldrich), 500 nM StemRegenin (StemCell Technologies), 500 nM UM729 (StemCell Technologies), 100 units/ml Penicillin and 100 g/ml Streptomycin (Thermo Scientific) (Pabst et al., 2014). Primary AML cells were plated in tissue culture-treated 96-well plates at a density of 0.5 x 10⁵ cells / 50 μl in each well. The cell lines KG-1 and THP-1 (DSMZ, Braunschweig, Germany) were also included and were cultured in RPMI-1640 medium supplemented with 10 % FBS (Thermo Scientific), 100 units/ml Penicillin and 100 g/ml Streptomycin (Thermo Scientific) and were plated in tissue culture-treated 96-well plates at a density of 0.2 x 10⁵ cells / 50 μl in each well.

Drug Senstitivy Assay

Drugs were dissolved and further diluted in dimethyl sulfoxide (DMSO, Millipore, Darmstadt, Germany) in eight 1:4 dilutions from 10 mM down to 0.6 µM. Diluted

drugs were further diluted 1:500 in culture medium and 50 µl were subsequently added to each well containing cells (0.5 x 10⁵ cells cells / well for the primary AML sample and 0.2 x 10⁵ cells / well for the cell lines KG-1 and THP-1) in 96-well plates, giving a final concentration of 0.1% DMSO and a corresponding drug concentration ranging between 10 μM and 0.6 nM. Cell viability was determined after 6 days (Lavallée et al., 2015) by the luminescent cell viability assay CellTiter-Glo 2.0 (Promega, Madison, WI), according to the manufacture's protocol. Luminescence was recoreded on the VeritasTM Microplate Luminometer (Turner Biosystems, Sunnyvale, CA). Cells treated only with 0.1% DMSO were used as negative control. Each drug concentration was performed in triplicates; negative controls were performed in quadruplicates. The percentage of inhibtion was determined by the following formula: 100 – (100 x (luminescence (drug) / mean luminescence (negative control)). Half maximal inhibitory concentration (IC50) was calculated using GraphPad Prism 6.0h (La Jolla, CA). The following drugs were used: cytosine β-D-arabinofuranoside (Ara-C, Sigma-Aldrich), daunorubicin hydrochloride (Daunorubicin, Sigma-Aldrich), bortezomib (Santa Cruz Biotechnology, Dallas, TX), SAHA (Vorinostat, Sigma-Aldrich), 5aza-2'-deoxycytidine (Decitabine, Sigma-Aldrich), and GSK1120212 (Trametinib, Adoq Biosciences, Irwin, CA).

RESULTS

Genomic Analyses at MDS/MPN-U Diagnosis and Progression to AML

To determine the copy number alterations present at AML presentation, high-resolution SNP array analysis was performed, which revealed the presence of an *MLL*-PTD as the only detectable genomic imbalance (Supplementary Fig. S5A). Validation of the rearrangement at the RNA level by PCR followed by Sanger sequencing revealed two variants corresponding to an in-frame duplication of *MLL* exons 2-8 and an out-of-frame

duplication of exons 5-8 and that the *MLL*-PTD was present already at diagnosis of MDS/MPN-U (Supplementary Fig. S5B-D).

The number of coding gene mutations at MDS/MPN-U and at AML presentation was determined by whole exome sequencing (Supplementary Table S1). DNA from cultured cells from a skin biopsy was used as constitutional DNA (referred to as germline sample). Eleven validated somatic non-silent mutations, including *DNMT3A* R882H and *NRAS* G13D (Supplementary Fig. S6A and B), were identified, all of which were present both at initial MDS/MPN-U diagnosis as well as at AML presentation (Table 1). The remaining mutations are not reported in COSMIC, but mutations at other sites in these genes have previously been seen in AML or in other cancer forms (Cancer Genome Atlas Research Network, 2013). The mutant allele frequencies of the identified mutations indicated that they were present in the dominant clone both at MDS/MPN-U diagnosis and at AML presentation (Table 1).

Directed Drug Assay Indicates Potent Response to MEK- and Proteasome Inhibition

We next investigated if we could utilize the genetic information obtained from the genome wide analyses to identify alternative treatment modalities for the patient using US Food and Drug administration (FDA) approved compounds. Six different drugs were chosen based on the literature and previous treatment of the patient; the chemotherapeutic drugs ara-C and daunorubicin, the proteasome inhibitor bortezomib, the histone deacetylate agent vorinostat, the hypomethylating drug decitabine, and the MEK inhibitor trametenib. We also included the AML cell lines THP-1 (expressing *MLL-MLLT3*) and KG-1 (expressing *FGFR1OP2-FGFR1*), both of which harbor mutant *NRAS* (Janssen et al., 1987).

The analysis revealed that the AML cells were highly sensitive towards the MEK inhibitor trametinib (Fig. 2F) and exhibited an IC50 close to that of the *NRAS* mutant

cell line THP-1 (33 nM and 3 nM, respectively). In contrast, despite that KG-1 also has an *NRAS* mutation it was non-responsive towards trametenib. No marked difference in the sensitivity towards ara-C, daunorubicin, bortezomib, and vorinostat was seen among the samples (Fig. 2A-D). Finally, the AML cells were less sensitive towards decitabine as compared with KG-1 (IC50 of 1984 nM and 81 nM, respectively).

DISCUSSION

MPD/MDS-U is a rare group of hematopoietic diseases with a poor prognosis that progress to AML in 23-54% (Cannella et al., 2008; DiNardo et al., 2014; Wang et al., 2014). To gain insight into the genetic changes associated with evolution to AML, we determined the coding genetic lesions of hematologic samples from a single patient at MPD/MDS-U diagnosis and at AML presentation. Our analyses identified an *MLL*-PTD as well as 11 additional non-silent mutations, including mutations in *NRAS* and *DNMT3A*. An *MLL*-PTD is present in approximately 8% of AML cases with a normal karyotype and is typically considered an adverse prognostic factor (Caligiuri et al., 1998; Döhner et al., 2002; Schlenk et al., 2008). However, younger patients with an *MLL*-PTD treated with an intensified consolidation therapy including autologous peripheral stem cell transplantation had similar outcomes to that of AML patients with normal karyotype lacking *MLL*-PTD, showing that intensified treatment may modulate the historically poor outcome of this leukemia subtype (Whitman et al., 2007).

Mutations in *DNMT3A* were first identified as part of a whole genome sequencing effort of an AML patient with a normal karyotype; mutations in this gene were highly recurrent in an extended cohort, in particular among patients with a cytogenetic profile associated with an intermediate risk (34%), including patients with a normal cytogenetics (37%) (Ley et al., 2010). Although mutations are found across the entire *DNMT3A* gene, the

R882 codon, identified also in our patient, is a known hot spot, with R822H being the most common substitution (Supplementary Fig. S6A). Several studies have shown that mutations in *DNMT3A* correlate with an inferior outcome (Ley et al., 2010; Thol et al., 2011; Yan et al., 2011); however, the largest study to date could not verify this; only among cytogenetically normal patients in the unfavorable subgroup, as defined by the European LeukemiaNet, had the presence of a R882 mutation a moderate negative prognostic effect (Gaidzik et al., 2013). *DNMT3A* mutations in secondary AML have been described to be present in the corresponding antecedent MDS or MPN, in a series of ten patients, suggestive of an early event (Fried et al., 2012). In addition to the *DNMT3A* mutation, our patient had an *NRAS* G13D; *NRAS* mutations occur in around 10-13% of patients with AML but do not confer any significant prognostic impact (Bacher et al., 2006; Schlenk et al., 2008).

All mutations identified at initial MDS/MPN-U diagnosis were present at AML presentation and no additional mutations were identified in the AML specimen. Furthermore, at the level of detection of our analysis, the mutant allele frequencies indicated that all mutations were present in the dominant leukemia clone both at initial MDS/MPN-U diagnosis as well as at AML presentation. Thus, it appears as if all of the mutations needed for AML were there, already two months before the AML diagnosis.

Despite a good initial response to chemotherapy, the patient experienced two extramedullary relapses with infiltrating immature myeloid cells (Supporting Information). To identify alternative treatment modalities that could be used at a future potential bone marrow relapse, we investigated the response of her AML cells ex vivo to a selected set of drugs. Because it is difficult to culture primary AML cells ex vivo without spontaneous differentiation (Mayani et al., 2009), we implemented the recently optimized culture conditions proposed to maintain AML self-renewal, mainly by antagonizing the aryl hydrocarbon receptor pathway (Pabst et al., 2014).

We found that that the patient's AML cells were sensitive towards inhibition of MEK ex vivo, suggesting a potential clinical benefit of this treatment. The AML cells had an IC50 for trametinib similar to that of RAS mutant primary MLL-rearranged AML samples (Lavallée et al., 2015). Likewise, the MLL positive NRAS-dependent cell line THP-1 (Burgess et al., 2014) proved highly sensitive, whereas KG-1 was non-responsive despite that fact that it harbors mutant NRAS (Long et al., 2014). Trametinib is a potent MEK inhibitor approved for BRAF mutant unresectable or metastatic melanoma, and has been proposed to have an increased efficacy in NRAS mutant AML (Burgess et al., 2014; Lavallée et al., 2015) and is in clinical trial for AML with mutant NRAS (clinicaltrials.gov identifier NCT01907815). Our data further demonstrate that the AML cells, as well as THP-1 and KG-1, were sensitive towards bortezomib (Horton et al., 2006; Oerlemans et al., 2008). Bortezomib in combination with vorinostat have shown high efficacy in primary infant MLL-rearranged acute lymphoblastic leukemia drug assays (Koss et al., 2014) and are in clinical trial as a combinatorial therapy for younger patients with leukemia (clinicaltrials.gov identifier NCT02419755). Similar to the ara-C resistant cell line THP-1 (Ge et al., 2004), the AML cells had relatively high IC50 for this drug. Finally, decitabine is approved for treatment of high-risk MDS (Im et al., 2014) and may improve the complete remission rates in AML (Metzeler et al., 2012) and MDS patients (Traina et al., 2014) with DNMT3A mutations. Notably, in our analyses, the AML sample was the least sensitive sample towards decitabine despite the fact that it harbors a *DNMT3A* mutation; the *DNMT3A* wild-type cell line KG-1 was more sensitive (Tiacci et al., 2012).

Taken together, genomic characterization using high resolution SNP array profiling and whole exome sequencing of the leukemic specimens from a woman presenting with MDS/MPN-U revealed the presence of twelve genetic lesions including a partial tandem duplication of *MLL* and missense mutations in *DNMT3A* and *NRAS*. The results of the

extended genetic analysis performed as part of this study can be used to confirm and monitor a possible bone marrow relapse, which would be helpful to make a decision on the need of systemic therapy. Her disease course together with her high-risk genetic lesions suggests a poor prognosis and that she may benefit from alternative treatment modalities, potentially by targeting the RAS signaling pathway using, e.g., the MEK inhibitor trametinib or by proteasome inhibition through bortezomib.

ACKNOWLEDGMENTS

The authors would like to thank Marianne Rissler for technical support regarding Illumina sequencing.

REFERENCES

- Adzhubei IA, Schmidt S, Peshkin L, Ramensky VE, Gerasimova A, Bork P, Kondrashov AS, Sunyaev SR. 2010. A method and server for predicting damaging missense mutations. Nat Methods 7:248–249.
- Bacher U, Haferlach T, Schoch C, Kern W, Schnittger S. 2006. Implications of NRAS mutations in AML: a study of 2502 patients. Blood 107:3847–3853.
- Burgess MR, Hwang E, Firestone AJ, Huang T, Xu J, Zuber J, Bohin N, Wen T, Kogan SC, Haigis KM, Sampath D, Lowe S, Shannon K, Li Q. 2014. Preclinical efficacy of MEK inhibition in Nras-mutant AML. Blood 124:3947–3955.
- Caligiuri MA, Strout MP, Schichman SA, Mrózek K, Arthur DC, Herzig GP, Baer MR, Schiffer CA, Heinonen K, Knuutila S, Nousiainen T, Ruutu T, Block AW, Schulman P, Pedersen-Bjergaard J, Croce CM, Bloomfield CD. 1996. Partial tandem duplication of ALL1 as a recurrent molecular defect in acute myeloid leukemia with trisomy 11. Cancer Res 56:1418–1425.
- Caligiuri MA, Strout MP, Lawrence D, Arthur DC, Baer MR, Yu F, Knuutila S, Mrózek K, Oberkircher AR, Marcucci G, la Chapelle de A, Elonen E, Block AW, Rao PN, Herzig GP, Powell BL, Ruutu T, Schiffer CA, Bloomfield CD. 1998. Rearrangement of ALL1 (MLL) in acute myeloid leukemia with normal cytogenetics. Cancer Res 58:55–59.
- Cancer Genome Atlas Research Network. 2013. Genomic and epigenomic landscapes of adult de novo acute myeloid leukemia. N Engl J Med 368:2059–2074.
- Cannella L, Breccia M, Latagliata R, Frustaci A, Alimena G. 2008. Clinical and prognostic features of patients with myelodysplastic/myeloproliferative syndrome categorized as unclassified (MDS/MPD-U) by WHO classification. Leuk Res 32:514–516.
- DePristo MA, Banks E, Poplin R, Garimella KV, Maguire JR, Hartl C, Philippakis AA, del Angel G, Rivas MA, Hanna M, McKenna A, Fennell TJ, Kernytsky AM, Sivachenko AY, Cibulskis K, Gabriel SB, Altshuler D, Daly MJ. 2011. A framework for variation discovery and genotyping using next-generation DNA sequencing data. Nat Genet 43:491–498.
- DiNardo CD, Daver N, Jain N, Pemmaraju N, Bueso-Ramos C, Yin CC, Pierce S, Jabbour E, Cortes JE, Kantarjian HM, Garcia-Manero G, Verstovsek S. 2014.

 Myelodysplastic/myeloproliferative neoplasms, unclassifiable (MDS/MPN, U): natural history and clinical outcome by treatment strategy. Leukemia 28:958–961.
- Döhner K, Tobis K, Ulrich R, Fröhling S, Benner A, Schlenk RF, Döhner H. 2002. Prognostic significance of partial tandem duplications of the MLL gene in adult patients 16 to 60 years old with acute myeloid leukemia and normal cytogenetics: a study of the Acute Myeloid Leukemia Study Group Ulm. J Clin Oncol 20:3254–3261.
- Ernst T, Chase A, Zoi K, Waghorn K, Hidalgo-Curtis C, Score J, Jones A, Grand F, Reiter A, Hochhaus A, Cross NCP. 2010. Transcription factor mutations in myelodysplastic/myeloproliferative neoplasms. Haematologica 95:1473–1480.
- Fried I, Bodner C, Pichler MM, Lind K, Beham-Schmid C, Quehenberger F, Sperr WR, Linkesch W, Sill H, Wölfler A. 2012. Frequency, onset and clinical impact of somatic DNMT3A mutations in therapy-related and secondary acute myeloid leukemia. Haematologica 97:246–250.
- Gaidzik VI, Schlenk RF, Paschka P, Stölzle A, Späth D, Kuendgen A, Lilienfeld-Toal von M, Brugger W, Derigs HG, Kremers S, Greil R, Raghavachar A, Ringhoffer M, Salih HR, Wattad M, Kirchen HG, Runde V, Heil G, Petzer AL, Girschikofsky M, Heuser M, Kayser S, Goehring G, Teleanu MV, Schlegelberger B, Ganser A, Krauter J, Bullinger L, Döhner H, Döhner K. 2013. Clinical impact of DNMT3A mutations in younger adult patients with acute myeloid leukemia: results of the AML Study Group (AMLSG). Blood

- 121:4769-4777.
- Ge Y, Jensen TL, Stout ML, Flatley RM, Grohar PJ, Ravindranath Y, Matherly LH, Taub JW. 2004. The role of cytidine deaminase and GATA1 mutations in the increased cytosine arabinoside sensitivity of Down syndrome myeloblasts and leukemia cell lines. Cancer Res 64:728–735.
- Hahm C, Huh HJ, Mun YC, Seong CM, Chung WS, Huh J. 2015. Genomic aberrations of myeloproliferative and myelodysplastic/myeloproliferative neoplasms in chronic phase and during disease progression. Int J Lab Hematol 37:181–189.
- Horton TM, Gannavarapu A, Blaney SM, D'Argenio DZ, Plon SE, Berg SL. 2006. Bortezomib interactions with chemotherapy agents in acute leukemia in vitro. Cancer Chemother Pharmacol 58:13–23.
- Im AP, Sehgal AR, Carroll MP, Smith BD, Tefferi A, Johnson DE, Boyiadzis M. 2014. DNMT3A and IDH mutations in acute myeloid leukemia and other myeloid malignancies: associations with prognosis and potential treatment strategies. Leukemia 28:1774–1783.
- Janssen JW, Steenvoorden AC, Lyons J, Anger B, Böhlke JU, Bos JL, Seliger H, Bartram CR. 1987. RAS gene mutations in acute and chronic myelocytic leukemias, chronic myeloproliferative disorders, and myelodysplastic syndromes. Proc Natl Acad Sci U.S.A. 84:9228–9232.
- Koss C, Nance S, Conelly M, Ma J, Shelat A, Cotton A, An Q, Cheng C, Metzger ML, Jeha S, Rubnitz JE, Downing JR, Guy K, Gruber TA. 2014. Targeted Inhibition of the MLL Transcriptional Complex By Proteosome Inhibitors Elicits a High Response Rate in Relapsed/Refractory MLL Rearranged Leukemia. ASH Abstract 972.
- Lavallée VP, Baccelli I, Krosl J, Wilhelm B, Barabé F, Gendron P, Boucher G, Lemieux S, Marinier A, Meloche S, Hébert J, Sauvageau G. 2015. The transcriptomic landscape and directed chemical interrogation of MLL-rearranged acute myeloid leukemias. Nat Genet 47:1030–1037.
- Ley TJ, Ding L, Walter MJ, McLellan MD, Lamprecht T, Larson DE, Kandoth C, Payton JE, Baty J, Welch J, Harris CC, Lichti CF, Townsend RR, Fulton RS, Dooling DJ, Koboldt DC, Schmidt H, Zhang Q, Osborne JR, Lin L, O'Laughlin M, McMichael JF, Delehaunty KD, McGrath SD, Fulton LA, Magrini VJ, Vickery TL, Hundal J, Cook LL, Conyers JJ, Swift GW, Reed JP, Alldredge PA, Wylie T, Walker J, Kalicki J, Watson MA, Heath S, Shannon WD, Varghese N, Nagarajan R, Westervelt P, Tomasson MH, Link DC, Graubert TA, DiPersio JF, Mardis ER, Wilson RK. 2010. DNMT3A mutations in acute myeloid leukemia. N Engl J Med 363:2424–2433.
- Li H, Durbin R. 2009. Fast and accurate short read alignment with Burrows-Wheeler transform. Bioinformatics 25:1754–1760.
- Long GV, Fung C, Menzies AM, Pupo GM, Carlino MS, Hyman J, Shahheydari H, Tembe V, Thompson JF, Saw RP, Howle J, Hayward NK, Johansson P, Scolyer RA, Kefford RF, Rizos H. 2014. Increased MAPK reactivation in early resistance to dabrafenib/trametinib combination therapy of BRAF-mutant metastatic melanoma. Nat Commun 5: 5694.
- Mayani H, Flores-Figueroa E, Chávez-González A. 2009. In vitro biology of human myeloid leukemia. Leuk Res 33:624–637.
- McKenna A, Hanna M, Banks E, Sivachenko A, Cibulskis K, Kernytsky A, Garimella K, Altshuler D, Gabriel S, Daly M, DePristo MA. 2010. The Genome Analysis Toolkit: a MapReduce framework for analyzing next-generation DNA sequencing data. Genome Res 20:1297–1303.
- Meggendorfer M, Bacher U, Alpermann T, Haferlach C, Kern W, Gambacorti-Passerini C, Haferlach T, Schnittger S. 2013. SETBP1 mutations occur in 9% of MDS/MPN and in 4% of MPN cases and are strongly associated with atypical CML, monosomy 7,

- isochromosome i(17)(q10), ASXL1 and CBL mutations. Leukemia 27:1852–1860.
- Meggendorfer M, Haferlach T, Jeromin S, Haferlach C, Kern W, Schnittger SA. 2014.

 Molecular Analyses of MDS/MPN Overlap Entities According to WHO Classification
 Reveal a Distinct Molecular Pattern for MDS/MPN, Unclassifiable. ASH Abstract 4618.
- Metzeler KH, Walker A, Geyer S, Garzon R, Klisovic RB, Bloomfield CD, Blum W, Marcucci G. 2012. DNMT3A mutations and response to the hypomethylating agent decitabine in acute myeloid leukemia. Leukemia 26:1106–1107.
- Ng PC, Henikoff S. 2003. SIFT: Predicting amino acid changes that affect protein function. Nucleic Acids Res. 31:3812–3814.
- Oerlemans R, Franke NE, Assaraf YG, Cloos J, van Zantwijk I, Berkers CR, Scheffer GL, Debipersad K, Vojtekova K, Lemos C, van der Heijden JW, Ylstra B, Peters GJ, Kaspers GL, Dijkmans BAC, Scheper RJ, Jansen G. 2008. Molecular basis of bortezomib resistance: proteasome subunit beta5 (PSMB5) gene mutation and overexpression of PSMB5 protein. Blood 112:2489–2499.
- Pabst C, Krosl J, Fares I, Boucher G, Ruel R, Marinier A, Lemieux S, Hébert J, Sauvageau, G. 2014. Identification of small molecules that support human leukemia stem cell activity ex vivo. Nat Methods 11:436–442.
- Saunders CT, Wong WSW, Swamy S, Becq J, Murray LJ, Cheetham RK. 2012. Strelka: accurate somatic small-variant calling from sequenced tumor-normal sample pairs. Bioinformatics 28:1811–1817.
- Schlenk RF, Döhner K, Krauter J, Fröhling S, Corbacioglu A, Bullinger L, Habdank M, Späth D, Morgan M, Benner A, Schlegelberger B, Heil G, Ganser A, Döhner H. German-Austrian Acute Myeloid Leukemia Study Group, 2008. Mutations and treatment outcome in cytogenetically normal acute myeloid leukemia. N Engl J Med 358:1909–1918.
- Thol F, Damm F, Lüdeking A, Winschel C, Wagner K, Morgan M, Yun H, Göhring G, Schlegelberger B, Hoelzer D, Lübbert M, Kanz L, Fiedler W, Kirchner H, Heil G, Krauter J, Ganser A, Heuser M. 2011. Incidence and prognostic influence of DNMT3A mutations in acute myeloid leukemia. J Clin Oncol 29:2889–2896.
- Tiacci E, Spanhol-Rosseto A, Martelli MP, Pasqualucci L, Quentmeier H, Grossmann V, Drexler HG, Falini B. 2012. The NPM1 wild-type OCI-AML2 and the NPM1-mutated OCI-AML3 cell lines carry DNMT3A mutations. Leukemia 26:554–557.
- Traina F, Visconte V, Elson P, Tabarroki A, Jankowska AM, Hasrouni E, Sugimoto Y, Szpurka H, Makishima H, O'Keefe CL, Sekeres MA, Advani AS, Kalaycio M, Copelan EA, Saunthararajah Y, Olalla Saad ST, Maciejewski JP, Tiu RV. 2014. Impact of molecular mutations on treatment response to DNMT inhibitors in myelodysplasia and related neoplasms. Leukemia 28:78–87.
- Vardiman JW, Thiele J, Arber DA, Brunning RD, Borowitz MJ, Porwit A, Harris NL, Le Beau MM, Hellström-Lindberg E, Tefferi A, Bloomfield CD. 2009. The 2008 revision of the World Health Organization (WHO) classification of myeloid neoplasms and acute leukemia: rationale and important changes. Blood 114:937–951.
- Wang K, Li M, Hakonarson H. 2010. ANNOVAR: functional annotation of genetic variants from high-throughput sequencing data. Nucleic Acids Res 38:e164.
- Wang SA, Hasserjian RP, Fox PS, Rogers HJ, Geyer JT, Chabot-Richards D, Weinzierl E, Hatem J, Jaso J, Kanagal-Shamanna R, Stingo FC, Patel KP, Mehrotra M, Bueso-Ramos C, Young KH, Dinardo CD, Verstovsek S, Tiu RV, Bagg A, Hsi ED, Arber DA, Foucar K, Luthra R, Orazi A. 2014. Atypical chronic myeloid leukemia is clinically distinct from unclassifiable myelodysplastic/myeloproliferative neoplasms. Blood 123:2645–2651.
- Whitman SP, Ruppert AS, Marcucci G, Mrózek K, Paschka P, Langer C, Baldus CD, Wen J, Vukosavljevic T, Powell BL, Carroll AJ, Kolitz JE, Larson RA, Caligiuri MA, Bloomfield CD. 2007. Long-term disease-free survivors with cytogenetically normal

- acute myeloid leukemia and MLL partial tandem duplication: a Cancer and Leukemia Group B study. Blood 109:5164–5167.
- Yan XJ, Xu J, Gu ZH, Pan CM, Lu G, Shen Y, Shi JY, Zhu YM, Tang L, Zhang XW, Liang WX, Mi JQ, Song HD, Li KQ, Chen Z, Chen SJ. 2011. Exome sequencing identifies somatic mutations of DNA methyltransferase gene DNMT3A in acute monocytic leukemia. Nat Genet 43:309–315.

FIGURE LEGEND

Figure 1. Ex vivo drug sensitivity assay of the AML sample. Dose-response curves and half maximal inhibitory concentration (IC50) for the primary AML sample (AML-D) and the AML cell lines THP-1 and KG-1 after 6 days of drug treatment revealed similar responses for all samples to (A) ara-C, (B) daunorubicin, (C) bortezomib, and (D) vorinostat. (E) Decitabine showed increased efficacy in KG-1 and (F) trametinib in THP-1 and the AML sample. Data presented as mean \pm s.e.m.

TABLE 1. Validated Somatic Mutations in the Diagnostic MDS/MPD-U Specimen and in the AML Sample.

Gene	RefSeq	Amino acid change	Chromosomal position ^a	Mutation type	Mutation present in Cosmic ^b	Mutant allele frequency MDS/MPN-U	Mutant allele frequency AML
TTC39A	NM_001080494	Q524fs	Chr1: 51754552	Framshift deletion	No	43%	37%
NRAS	NM_002524	G13D	Chr1: 115258744	Missense	Yes	43%	38%
DNMT3A	NM_022552	R882H	Chr2: 25457242	Missense	Yes	52%	37%
POTEE	NM_001083538	R795H	Chr2: 132021412	Missense	No	%95	48%
RNF123	NM_022064	S432F	Chr3: 49738941	Missense	No	47%	52%
CNTN3	NM_020872	R206X	Chr3: 74420389	Nonsense	No	37%	35%
COL19A1	NM_001858	F1015S	Chr6: 70900035	Missense	No	49%	37%
POLR3A	NM_007055	P607S	Chr10: 79769385	Missense	No	42%	ND^{c}
BUD13	NM_001159736	R132C	Chr11: 116633911	Missense	No	37%	33%
C190rf80	NM_018687	R85W	Chr19; 11350566	Missense	No	42%	36%
SRPX2	NM_014467	R110H	ChrX: 99917338	Missense	No	53%	44%

^a The chromosomal position is given based on Hg19.

^b http://cancer.sanger.ac.uk/cancergenome/projects/cosmic/.

[°] ND, not detected in the whole exome sequencing data for this sample; however, this mutation was validated both with Sanger and deep sequencing and was thus present also in the AML sample.

FIGURE 1

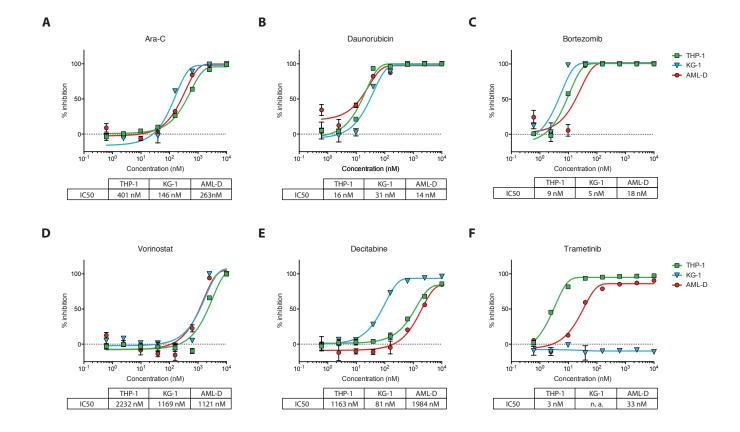

Supporting Information for

Genomic Profiling and Directed Ex Vivo Drug Analysis of an Unclassifiable

Myelodysplastic/Myeloproliferative Neoplasm Progressing into Acute Myeloid

Leukemia

Supplementary Table S1. Whole Exome Sequencing Coverage Data

			% of coding exons with coverage				
Patient	Type	Nucleotides sequenced	>5x	>10x	>20x	>30x	>50x
AML01D	MDS/MPD –U diagnosis	2 771 631 010	98.8	96.9	88.6	76.0	50.7
AML01A	AML diagnosis	2 724 132 239	98.6	96.4	86.9	73.7	48.9
AML01G	Germline	2 702 500 189	99.1	97.6	90.9	79.1	52.6

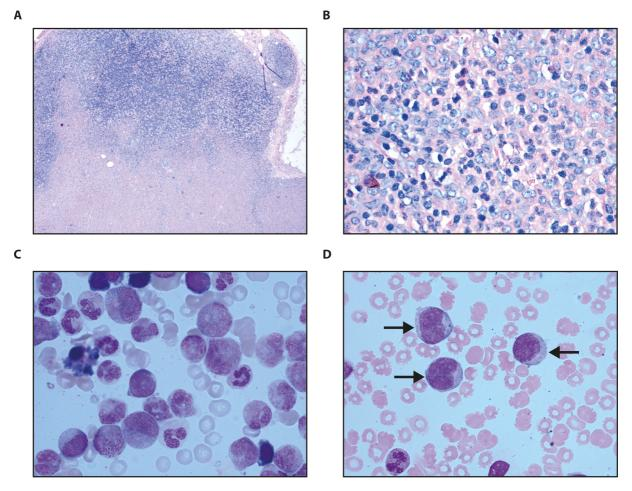

Supplementary Figure S1. Pathological evaluation by immunohistochemistry and flow cytometry. (A) Hematoxylin-eosin stain of the lymph node biopsy at MDS/MPN-U diagnosis revealed a disrupted cellular architecture as indicated by the presence of the lighter stained area in the lower half of the image (10x). (B) High power (60x) of the hematoxylin-eosin stain of the lymph node revealed a diffuse infiltrate of highly proliferating myeloid cells that stained positive for Ki67 (see Supplementary Fig. S2), including blast-like immature cells, monocytoid cells, and dysplastic granulocytes. (C) Bone marrow smear at MDS/MPN-U diagnosis shows dysplastic granulocytes including many eosinophils. (D) The bone marrow smear at AML diagnosis revealed promonocytes (left center, two cells) and monoblasts (right center, one cell) at a high frequency.

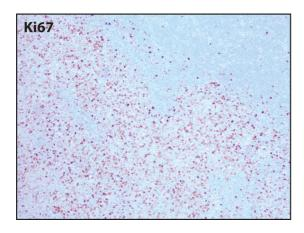

Supplementary Figure S2. The lymph node at MDS/MPN-U diagnosis contained a high number of proliferating cells, as determined by Ki67 staining.

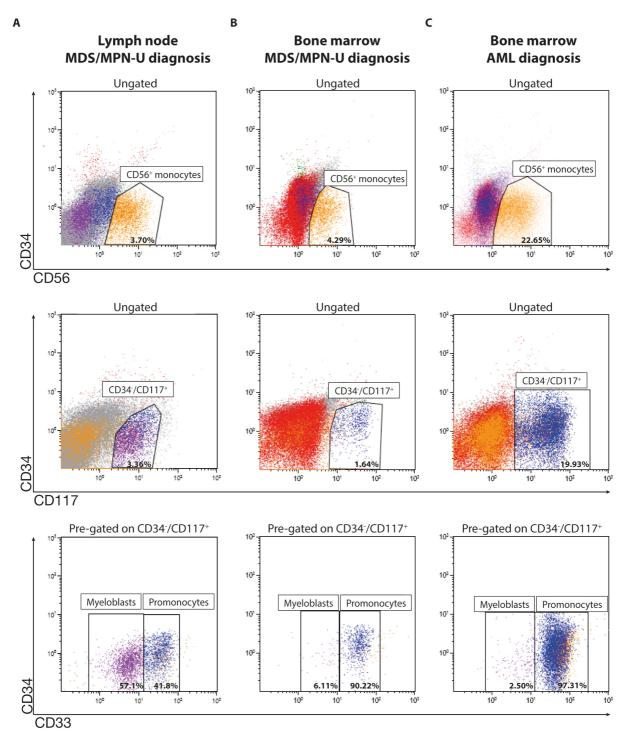

Supplementary Figure S3. (A) At MDS/MPN-U diagnosis, flow cytometric analysis of the lymph node revealed an abnormal amount of monocytes (3.7%), promonocytes (41.8%, i.e. 1.4% of the total population) and myeloblasts (57.1%, i.e. 1.9% of the total population). (B) Flow cytometric analysis of the bone marrow at MDS/MPN-U diagnosis closely resembled that of the lymph node given abnormal amount of monocytes (4.3%) and promonocytes (90.2%, i.e. 1.5% of the total population) but with a much lower frequency of myeloblasts

(6.1%, i.e. 0.1% of the total population). (C) The same populations were found at high frequencies in the bone marrow at AML diagnosis; monocytes (22.7%), promonocytes (97.3%, i.e. 19.4% of the total population), and myeloblasts (2.5%, i.e. 0.5% of the total population). However, there was a loss of CD56 on the promonocyte-like cells (data not shown).

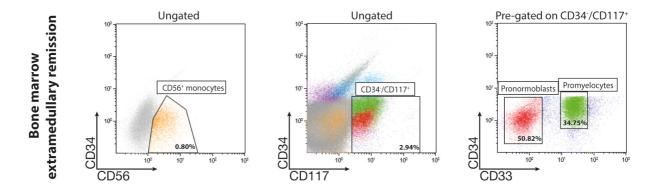

Supplementary Figure S4. Three months post radiation therapy of the first extramedullary relapse, no leukemic cells could be detected in the bone marrow.

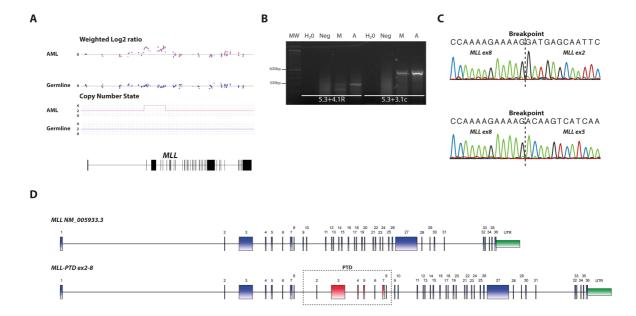

Supplementary Figure S5. (A) High resolution SNP array analysis revealed a partial-tandem duplication of *KMT2A/MLL* (*MLL*-PTD) as the only detectable copy number alteration. (B) The *MLL*-PTD was confirmed by RT-PCR using two different primer pairs (5.3 + 4.1R and 5.3 + 3.1c) on the MDS/MPN-U (M) and the AML sample (A), respectively, followed by Sanger sequencing. (C) Sequencing revealed the presence of two different variants, one fusing *MLL* exon 8 to exon 2 (in-frame, primer pair 5.3 + 3.1c) and the other *MLL* exon 8 to exon 5 (out-of-frame, primer pair 5.3 + 4.1R) and that the *MLL*-PTD was present also at initial MDS/MPN-U diagnosis. (D) Schematic DNA structure of the *MLL*-PTD, wild-type exons are shown in blue and duplicated exons in red.

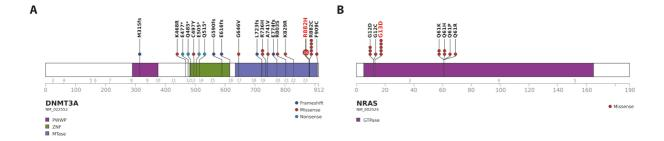

Supplementary Figure S6. (A) Mutations in *DNMT3A* among AML cases with a normal karyotype as reported by the Cancer Genome Atlas network (Cancer Genome Atlas Research Network, 2013), with the variant detected in our patient (R882H) marked in red, showing that this is the most frequent *DNMT3A* mutation. (B) The same data shown for *NRAS*, but here, mutations occurring in the whole AML cohort are depicted, again with the specific mutation found in our patient highlighted in red.

Patient history

A 39-year-old woman presented with an atypical bone marrow disease in March 2012. One year before initial presentation, she experienced joint aches and borderline anemia (Hb of 116 g/l); six months before initial diagnosis, she became very tired and two months before she quickly lost 13 kg of weight. At diagnosis, she had pronounced leukocytosis, with increased neutrophils, monocytes, and appearance of immature blood cells including blasts. Her peripheral blood cell counts at diagnosis were: white blood cells 45 x 10⁹/l (72% neutrophils, 7% monocytes, 1.8% promyelocytes, 1.8% metamyelocytes, 0.4% myelocytes, and (0.9% blasts), platelets 61 x 10⁹/l, and Hb 68 g/l. She presented with cervical lymphadenopathy and a soft tissue mass in the submandibular gland. The tumor masses were evaluated by a pathologist and determined to be a myelodysplastic/myeloproliferative neoplasm, unclassifiable (MDS/MPN-U). A bone marrow aspirate showed 1.5% promonocytes (CD117⁺/CD33⁺/CD34⁻/HLA⁻DR⁺/CD135⁺/CD133⁺) and 4.3% abnormal monocytes (CD56⁺/CD123⁺/CD135⁺).

Clinical genetic diagnostics revealed a normal female karyotype and lack of the t(9;22)(q34;q11)/BCR-ABL1 fusion gene, del(4)(q12)/FIP1L1-PDGFRA rearrangement and JAK2 mutations (codon V617 and exon 12 investigated). Treatment was started with hydroxyurea and she received multiple blood transfusions. Two months after initial presentation (in May) she developed a further increase in leukocytes (90.7 x 10⁹/l), monocytes (16.1 x 10⁹/l), and blast cells (4.8 x 10⁹/l), fever, and gingivitis. A bone marrow aspirate showed high cellularity, 24% of myeloid blast cells, and a high frequency of atypical monocytes and eosinophils. The immunophenotype was similar to the initial bone marrow CD117⁺/CD33⁺/CD34⁻/HLA⁻ examination with 19.4% promonocytelike cells DR⁺/CD135⁺/CD133⁺⁻ and 22.7% abnormal monocytes (CD56⁺/CD123⁺/CD135⁺); AML was diagnosed. Induction and consolidation therapy was given with daunorubicin and cytarabine.

She subsequently underwent allogeneic bone marrow transplantation in first complete remission in September 2012 and was allografted with cells from an unrelated donor after a myeloablative conditioning with total body irradiation and high dose cyclophosphamide. The patient developed a skin graft-versus-host-disease that was treated with steroids.

Twenty-one months after initial MDS/MPN-U diagnosis, in December 2013, the patient relapsed with a local tumor mass in her right breast and underwent local radiation therapy. Pathological evaluation revealed infiltration of immature myeloid cells (MPO⁺, CD117⁺, CD68⁺). At that time, no leukemic cells could be detected in the bone marrow. Twenty-one months after her first relapse, she developed a second extramedullary relapse with a parasternal soft tissue tumor mass, and was treated with local radiation therapy.